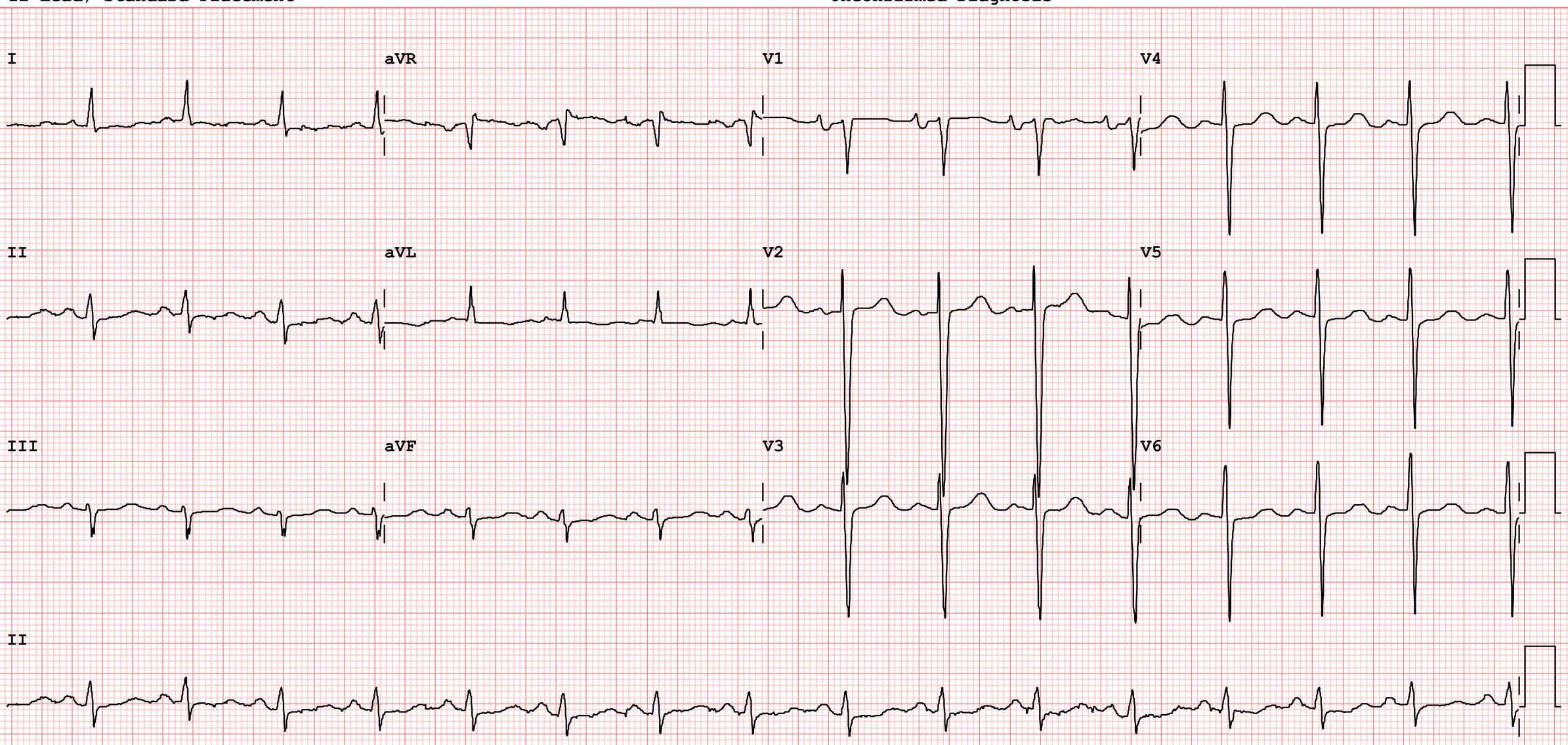
KANNA KOMURAIAH 10/12/2021 12:44:18

54 Years Male SRINIVASA HEART CENTRE,HNK,WGL.

Rate	96	. SINUS RHYTHM.....normal P axis, V-rate 50- 99
RR	625	. LEFT ATRIAL ENLARGEMENT.....P, P'>60mS, <-0.15mV V1
PR	183	. ABNORMAL R-WAVE PROGRESSION, LATE TRANSITION.....QRS area<0 in V5/V6
QRSD	93	. PROBABLE LVH WITH SECONDARY REPOL ABNRM.....multiple LVH criteria
QT	388	. BORDERLINE PROLONGED QT INTERVAL.....QTc >475mS
QTcB	491	
QTcF	454	
--AXIS--		
P	63	
QRS	-5	
T	119	

- ABNORMAL ECG -

12 Lead; Standard Placement Unconfirmed Diagnosis



Device: Speed: 25 mm/sec Limb: 10 mm/mV Chest: 10.0 mm/mV F 60~ 0.15-150 Hz 100B CL P?